Supplementary Materials

Supplementary statistical analyses

In both the ALFA and ADNI cohorts, main effects of CSF $A\beta_{42/40}$, age, sex, and *APOE*- $\epsilon 4$ on $A\beta$ -PET uptake were assessed by setting up a voxel-wise linear regression in SPM12 (https://www.fil.ion.ucl.ac.uk/spm/), with the normalized and smoothed SUVR individual parametric maps entered as dependent variables, while modeling the above mentioned factors as independent explanatory variables. Results were considered significant if surviving a voxel-level threshold of p<0.001 applying a cluster extent correction of 100 contiguous voxels (k > 100).

Centiloid composite region of interest (ROI)

Fig. S1 shows a surface rendering of the Centiloid composite ROI.

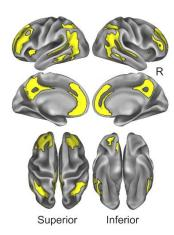

Supplementary figure 1 – Centiloid composite ROI

Supplementary results

Main effect of CSF A β 42/40, age and APOE- ϵ 4 on cortical amyloid deposition

In both cohorts, Continuous CSF A β 42/40 was strongly and negatively associated to A β -PET uptake in widespread regions across the cortical mantle known to be target of early A β deposition (Chételat et al., 2013). Age was significantly related to a higher cortical A β deposition, even though the effect was much more prominent and widespread in ALFA, compared to ADNI. The effects of sex were marginal, and mostly indicating a higher deposition in woman compared to men in midline cortical areas including anterior and middle cingulate cortex, in both cohorts. There was no significant effect of $APOE-\epsilon 4$ on to A β -PET retention, however, removing CSF A β 42/40 from the model resulted in a significant main effect of the $\epsilon 4$ allele, indicating a higher A β deposition in carrier vs. non-carriers, across the cingulate cortex as well as in superior temporal areas (Fig. S2).

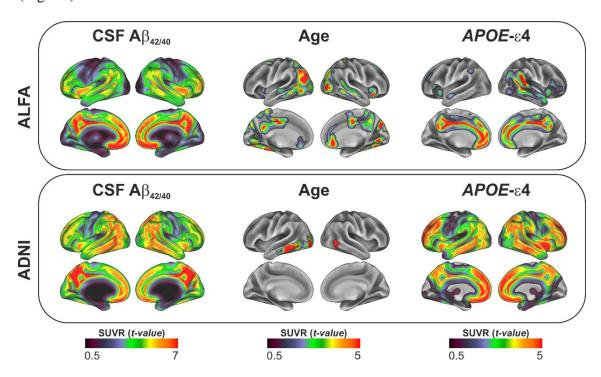

Supplementary figure 2 – Main effects of CSF A β 42/40, age and *APOE*- ϵ 4 on A β PET tracer retention in both cohorts

 $\begin{tabular}{ll} \textbf{Supplementary Table 1} - \textbf{List of Desikan-Killiany labels included in Braak stages and composite Centiloid ROIs \end{tabular}$

		Desikan-Killiany labels
Centiloid		
		Rostral middle frontal; Caudal middle frontal; Pars triangularis; Pars opercularis; Inferior parietal; Banks of superior temporal sulcus; middle temporal; Rostral anterior cingulate; Caudal anterior cingulate; Isthmus cingulate; Medial orbitofrontal; Putamen, Pallidum.
Braak		
stage		
	I-II	Entorhinal cortex; Hippocampus
	III-	Fusiform; Lingual; Amygdala; Inferior temporal; Middle temporal;
	IV	Temporal pole; Thalamus; Isthmus cingulate; Insula
	V-	Superior frontal; Paracentral; Precuneus; Cuneus; Pericalcarine;
	VI	Rostral middle frontal; Caudal middle frontal; Precentral;
		Postcentral, Superior parietal; Lateral occipital; Transverse
		temporal; Banks of superior temporal sulcus; Superior temporal;
		Caudate; Putamen

Supplementary References

Chetelat G, La Joie R, Villain N, Perrotin A, de La Sayette V, Eustache F, *et al.* Amyloid imaging in cognitively normal individuals, at-risk populations and preclinical Alzheimer's disease. NeuroImage Clinical 2013; 2: 356-65.